

# Pityriasis Rubra Pilaris: A Report of Two Cases and Literature Review

Mirjana PARAVINA\*, Milanka LJUBENOVIĆ, Ivana BINIĆ,  
Mirjana MILOSAVLJEVIĆ, Milenko STANOJEVIĆ, Ljiljana NIKOLIĆ

Faculty of Medicine, University of Niš, Serbia  
Clinic of Skin and Venereal Diseases, Clinical Center of Niš, Republic of Serbia

\*Correspondence: Mirjana Paravina, E-mail: mirjanaparavina@gmail.com

UDC 616.5-002.18-091.8

DE GRUYTER  
OPEN

## Abstract

Pityriasis rubra pilaris (PRP) is an idiopathic inflammatory hyperproliferative chronic dermatosis characterized by: perifollicular coalescing papules with central keratotic acuminate plugs gradually submerged in sheets of erythema; perifollicular erythema with islands of unaffected skin; palmoplantar keratoderma; diffuse desquamation which typically spreads from the head down to the feet. The cause of the condition is unknown, but possible etiological factors include: vitamin A deficiency, trauma, infections, autoimmune mechanisms, and malignancies. Taking into account different age of onset, clinical course, morphology and prognosis, there are six different types of the disease: two in adults (classical and atypical); three in children (classical, circumscribed and atypical); one in individuals infected with human immunodeficiency virus.

This paper presents two male patients with clinical symptoms of classical PRP, 53 and 69 years of age at the onset of the disease, with rapid generalized involvement, typical erythematous perifollicular papules, islands of unaffected skin, palmoplantar hyperkeratosis with a waxy appearance and nail changes. The diagnosis was based on clinical findings and histopathologic analysis. Apart from topical therapy with emollients, corticosteroids and keratolytics, they received systemic retinoids and corticosteroids, which resulted in improvement of skin lesions.

It is extremely important to consider the possible triggering factors, establish the diagnosis as soon as possible and begin proper treatment.

## Key words

Pityriasis Rubra Pilaris + diagnosis + classification + therapy; Diagnosis, Differential; Case Reports; Dermatologic Agents; Treatment Outcome; Review

Pityriasis rubra pilaris (PRP) (synonyms - lichen ruber pilaris, lichen ruber acuminatus, Devergie's disease) (1), is an idiopathic inflammatory hyperproliferative dermatosis which is characterized by: follicular hyperkeratotic papules grouped into broad erythematous patches with islands of unaffected skin, palmoplantar keratoderma, diffuse follicular squamous papules of the scalp, and often present progressive exfoliative erythroderma (2, 3, 4). The name of the disease comes from Latin words for: redness (Lat. *rubra*), desquamation (Lat. *pityriasis*) and follicular inflammation (Lat. *pilaris*). It was first

described in 1835 by Claudio Tarral, but he did not consider it to be a separate entity, but a variant of psoriasis (5). In 1856, Alphonse Devergie described "pityriasis pilaris" as a combination of follicular lesions and psoriasis palmaris, pityriasis capillitii and pityriasis rubra, naming Tarral's case as pityriasis pilaris (6), while in 1877 Richaud recognized it as a distinct entity (7). In 1889, Ernest Besnier named this condition - pityriasis rubra pilaris (8), whereas in 1910, De Beurmann first described the familial form of PRP (9).

The incidence of PRP is low: in the United States it has been reported to occur with 1: 3500 to 1 :

5000 patients presenting in dermatology clinics (10), in India, 1 case in every 500 new pediatric patients with a dermatologic disease (11). It occurs equally in male and female patients; in childhood, the male to female ratio is 3:2 (3). It affects members of all races, but it is less common in black people. Although PRP may occur at any age (10), it most commonly affects those in their first, second, fifth or sixth decades of life (1). Usually these are sporadic acquired forms, familial forms are rare, being rather transplacentally transmitted (1), than inherited in an autosomal dominant or autosomal recessive or X-linked fashion (3, 12).

Based on the age of onset, clinical course, morphology and prognosis, in 1980 Griffiths (13) classified PRP into five types: two adult types (classical and atypical) and three juvenile types (classic, circumscribed and atypical). In 1983, Larregue et al. (14) described a new variant, as a subtype of type III, acute or postinfection juvenile PRP (15). The characteristics of this type include: a) no familial

occurrence; b) begins at early childhood, after the first year of life; c) previous infectious episode; d) scarlatiniform erythema followed by the appearance of follicular papules; e) no laboratory abnormalities, except for those derived from the infectious process; f) clinical appearance similar to classic juvenile PRP, and g) acute course with good outcomes, although resolution may be slow, and no tendency toward recurrence.

In 1994, Piampongsant and Akaraphant (16) analyzed 168 patients with PRP and proposed a new classification that distinguished the following 4 types of PRP based on clinical appearance: 1. salmon-colored or erythematous thick plaques on the palms and soles, which extend beyond the dorsopalmar and plantar junctions; 2. circumscribed scaly erythematous patches on the elbows and knees; 3. patches involving large areas of the trunk which are not generalized; 4. exfoliative erythroderma associated with diffuse follicular plugging. However, in practice, Griffiths classification is still actual, although in 1995 (17) sixth type was added: PRP associated with human immunodeficiency virus (HIV) infection, which differs from other types in terms of clinical course and poor prognosis (18).



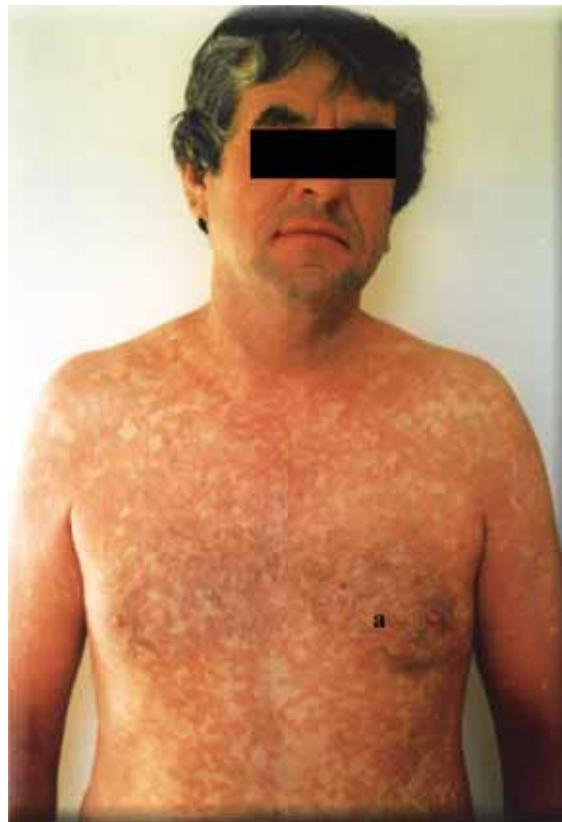

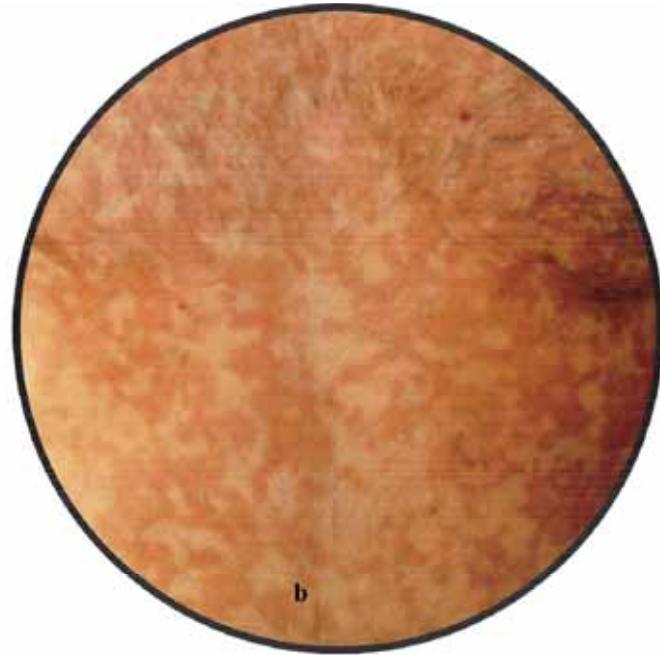

**Figure 1.** The skin of the abdomen: a) intense individual and coalescing erythematous plaques covered with thin whitish poorly adherent scales with well demarcated islands of unaffected skin; b) an enhanced detail



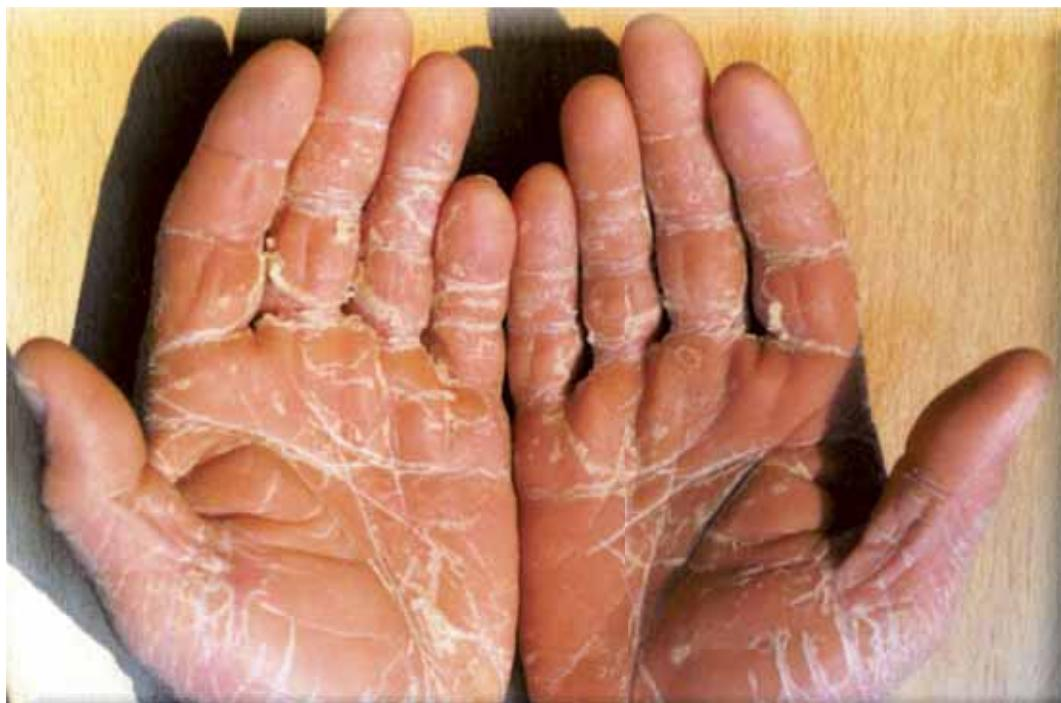

**Figure 2.** Palmar hyperkeratosis with a waxy appearance with shallow rhagades and a marked lamellar desquamation

## Case reports

Patient 1. A 53-year-old farmer, with a diagnosis of erythroderma, was admitted due to skin changes that appeared 15 days earlier including redness and itching of the scalp, which soon spread to the whole body. His personal and family medical histories were unremarkable. The dermatological examination revealed: intense erythematous plaques on the whole body, especially on arms and legs, covered with thin whitish poorly adherent scales with well demarcated islands of unaffected skin (Figure 1); the skin of the face and scalp was erythematous with fine velvety desquamation; the hands and feet were edematous with palmoplantar hyperkeratosis and a waxy appearance, shallow rhagades and a marked lamellar desquamation mostly on the palms (Figure 2).

### Laboratory test results

All relevant laboratory findings were within normal limits, except for slightly elevated cholesterol and triglyceride levels.

### Histopathological analysis

Histopathological examination of the fully developed erythematous lesion showed a moderate to prominent orthokeratosis with alternating

parakeratosis, mild acanthosis with short and broad rete ridges; a nonspecific perivascular infiltrate in the papillary and subpapillary dermis composed predominantly of lymphocytes (Figure 3).

### Therapy

The patient received a systemic corticosteroid therapy for 15 days and after initial improvement, acitretin was initiated at a dose of 75 mg per day, which was gradually reduced to 25 mg per day; topical treatment included corticosteroids, emollients and keratolytics. On discharge, the patient showed a significant improvement of skin lesions.

Patient 2. A 70-year-old retired male patient, diagnosed with erythroderma, was admitted due to skin changes that began 6 months earlier on his right cheek with redness, itching and subsequent scaling. The skin lesions then spread to the chest, abdomen, shoulders and back, with intense itching. Almost from the beginning, the disease also affected the palms, soles and nails, with painful thickening. A month before admission, the patient developed burning in the eyes and his eyelids were stuck together in the morning. He received outpatient treatment without



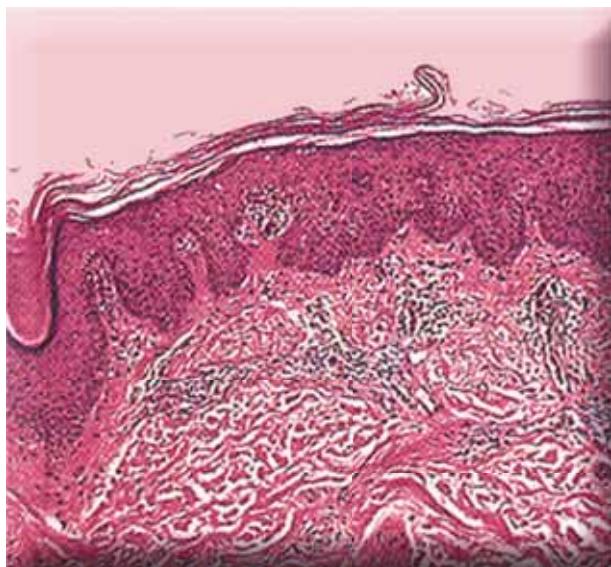

**Figure 3.** Fully developed erythematous lesion: moderate to prominent orthokeratosis with alternating parakeratosis in the epidermis, mild acanthosis with short and broad rete ridges; a nonspecific perivascular infiltrate in the papillary and subpapillary dermis composed predominantly of lymphocytes (HE stain, x 50)

significant improvement, and when the changes spread to the whole body, half a year after the onset of symptoms, he was referred to hospital for examination and treatment. Apart from elevated blood pressure, the patient's personal and family history were unremarkable; dermatological examination showed: pinhead-sized erythematous follicular papules on the chest and abdomen, single or coalescing, forming plaques with whitish pityriasiform scaling (Figure 4); red-orange lesions with diffuse thickening were found on the face, neck, back, arms and legs, covered with whitish scales with islets of healthy skin (Figure 5); the skin of both palms and soles was thickened, yellowish-brown with a wax appearance (Figure 6); the distal third parts of the nail plates of the fingers and toes were yellowish and thickened, with longitudinal ridging and subungual hyperkeratosis.

#### Laboratory test results

All relevant laboratory findings were within normal limits. After examination, the ophthalmologist diagnosed blepharoconjunctivitis, and 3% solution of boric acid eye drops was introduced, as well as chloramphenicol eye ointment.



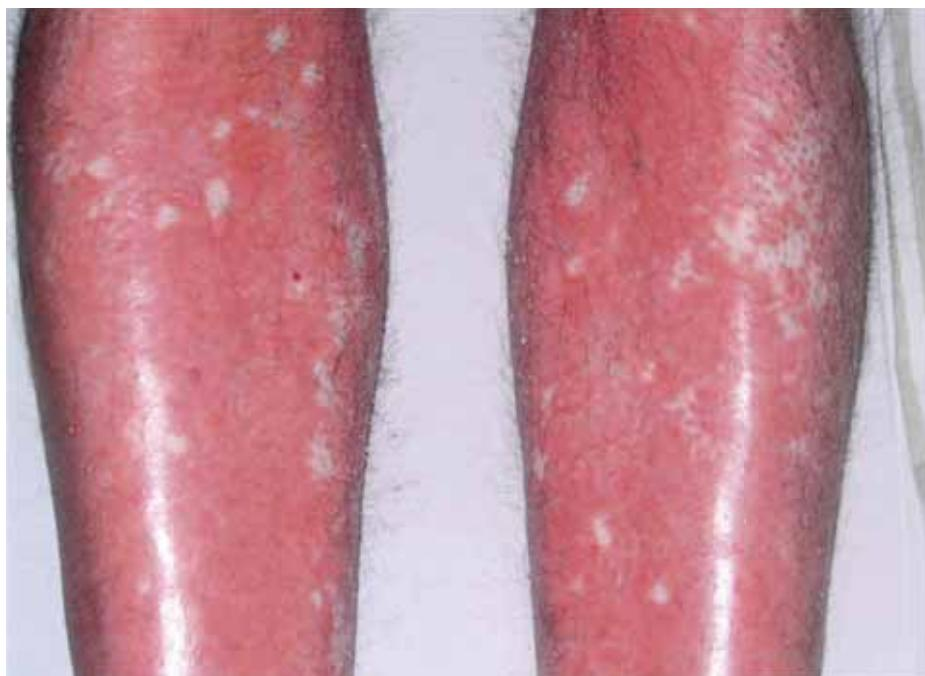

**Figure 4.** Red-orange lesions with diffuse thickening on the legs, covered with whitish scales with islets of healthy skin



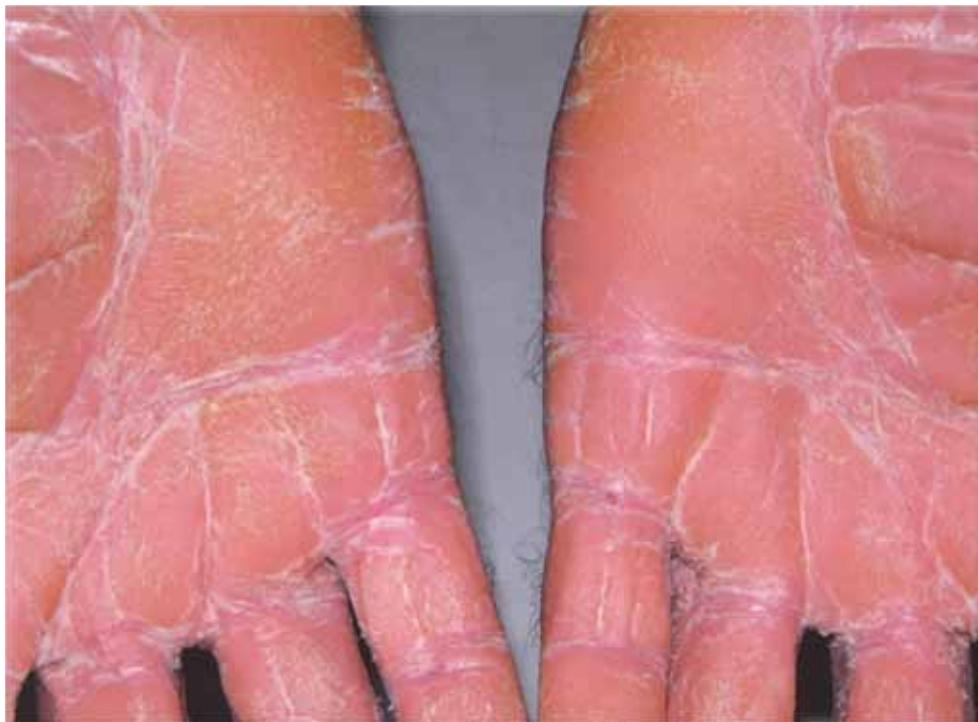

**Figure 5.** The skin of both palms and soles is thickened, yellowish-brown with a waxy appearance

#### *Histopathological analysis*

Histopathological examination of the areas corresponding to follicular papules showed: dilated infundibulum filled with orthokeratotic plug; the hairs were present, but reduced in volume (Figure 7); perifollicular parakeratosis; mild perifollicular lymphocytic infiltrate.

#### *Therapy*

The treatment was initiated with parenteral methylprednisolone (the initial dosage of 80 mg per day, with gradual reduction of the daily dose), and systemic antihistamines; topical treatment included corticosteroids, emollients and keratolytics. The patient was discharged in a much improved condition: reduced erythema, desquamation and infiltration of the skin, especially on the palms and soles.

#### **Discussion and a Literature Review**

PRP is rare heterogeneous dermatosis with unclear etiology and pathogenesis (19, 20). The skin lesions are the result of hyperproliferation of keratinocytes in the epidermis and inflammation in the dermis. In conjunction with the genetic background,

different infectious, endogenous and environmental triggers, such as vitamin A deficiency, autoimmune, neoplastic, and traumatic have been sought, but none has been conclusively associated with the disease (1, 21, 22). Thus, no positive correlation between vitamin A deficiency and PRP has been established, whereas beneficial effects of vitamin A in PRP therapy are compared with its therapeutic efficacy in the treatment of dermatoses with follicular and nonfollicular keratosis, where no vitamin A deficiency has been determined. The potential etiological role of inadequate vitamin A transport due to lack of retinol-binding protein requires further verification. According to the National Organization for Rare Disorders, PRP may develop due to abnormalities in the way the body processes vitamin A (22). In the literature, some cases of PRP were preceded by upper respiratory tract infections, in children usually triggered by streptococcal superantigen (15, 23), varicella virus (24), cytomegalovirus (21), Epstein Barr virus (19), vaccination against diphtheria-tetanus-polio, flu vaccination, and vaccination against measles, mumps and rubella (25, 26). Cases associated with HIV infection have also been reported



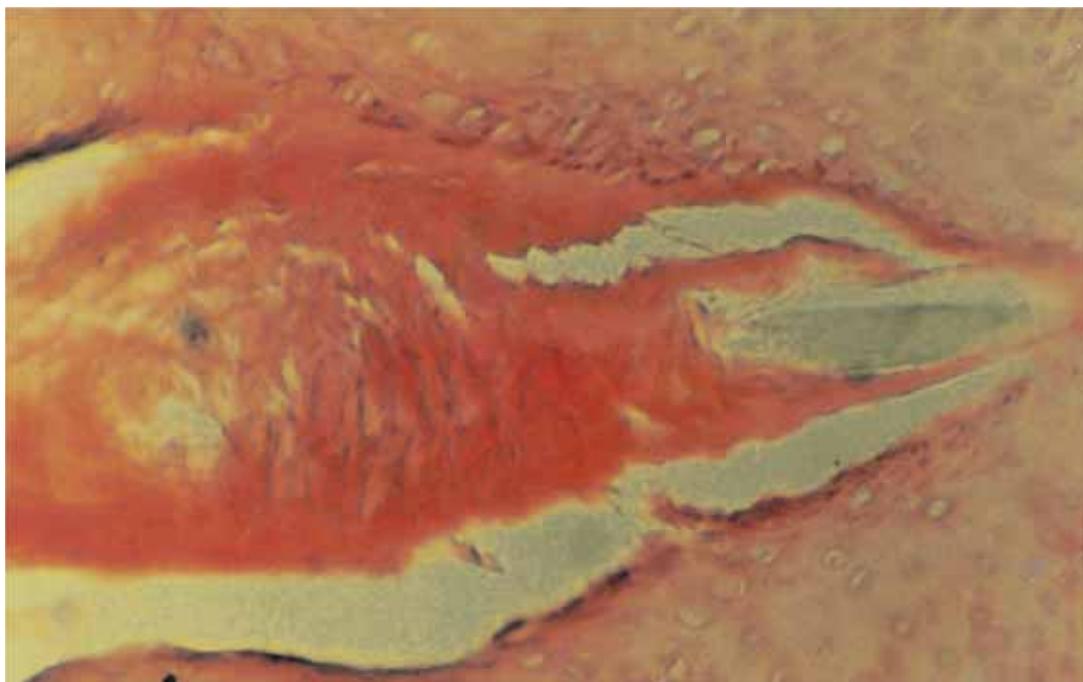

**Figure 6.** Areas corresponding to follicular papules show: dilated infundibulum filled with orthokeratotic plug; the hair is present, but reduced in volume (HE stain, x 400)

(17, 27). It seems that infections and other triggers act only as initiators of the aberrant cell-mediated immune response. The absence of prodromic symptoms in both our patients, as in most cases, cannot eliminate the possibility of an asymptomatic illness triggering PRP.

Besides acquired, sporadic cases, familial cases of PRP have been reported, most commonly with autosomal dominant inheritance (10). Mutations in the CARD14 gene on chromosome 17q25 (28), which encodes a group of interactive protein known as nuclear factor-kappa B (NF- $\kappa$ B), have been found in some families. NF- $\kappa$ B regulates the activity of multiple genes, including genes that control immune responses and inflammatory reactions; CARD14 gene mutations enhance the activation of NF- $\kappa$ B signaling pathway which causes an aberrant inflammatory response. The CARD14 protein is found in many of the body's tissues, but it is particularly abundant in the skin, where it appears to play important roles in regulating inflammatory reactions. Data obtained recently (28), demonstrate that autosomal-dominant PRP is allelic to familial psoriasis, which was recently shown to be caused also by mutations in CARD14 gene (29).

In PRP, skin, nails, mucous membranes, and eyes can be affected (10). The skin is typically

orange-red or salmon-colored with scaly plaques, with sharp borders, with islands of unaffected skin not exceeding 1.5 cm in diameter. The nails show a yellow-brown discoloration, subungual hyperkeratosis, nail-plate thickening, and splinter hemorrhages. Lesions of the mucous membranes include white plaques confined to the palate, bilateral gray-white plaques with a rough surface in the buccal mucosa and erythematous lesions, even erosions (30). Complications may involve the eyes: ectropion, blurred vision and dry eyes.

Griffith's classification (13), which is generally used, gives precise descriptions of the PRP types.

Type I is classic adult pityriasis rubra pilaris which accounts for 50 to 55% of all cases (4). The onset is acute, it is sporadic and there are no familial cases. PRP is characterized by cephalocaudal progression. Scarring alopecia may also develop (31). It has the best prognosis: about 80% of patients have remission in an average of 3 years. One reported case resolved spontaneously after 20 years (32).

Type II is atypical, accounting for 5% of patients. It is characterized by: marked desquamation, thin hair, increased palmoplantar keratosis, ichthyosiform lamellar scales, alopecia, incomplete erythroderma,

sometimes with psoriasiform appearance, but never progresses to psoriasis, and has no cephalocaudal spread. It has a long-term chronic course (11), and lasts several years (10).

Type III is a classic juvenile type, and accounts for 10% of all patients with PRP (3); it has the same clinical picture as Type I, but its onset is within the first 2 years of life and the course is more favorable in children compared with adults. Classical juvenile type may progress into circumscribed form. Initially, it may resemble other superantigen-mediated diseases: staphylococcal scalded skin syndrome (SSSS), scarlet fever, toxic shock syndrome, and Kawasaki disease. It is featured by raspberry tongue, shiny, chapped lips, flexural (particularly perineal) erythema followed by peeling, palmo-plantar erythema, and generalized rash, whereas usual lesions appear days or weeks later. Symptoms spontaneously resolve within 3 years or earlier (10). In 6% of patients self-limitation occurs in the first year, and in 90% in three years.

Type IV is circumscribed juvenile PRP and it occurs in prepubertal children or young adults. This form accounts for about 25% of all cases. It is characterized by sharply demarcated areas of follicular hyperkeratosis and erythema of the knees and the elbows. Sometimes it is extremely difficult to distinguish it from psoriasis. The long-term outcome is unclear; it rarely progresses; it may resolve spontaneously, but may also be persistent and last for several years (33).

Type V is atypical juvenile generalized chronic PRP. Most familial PRP cases belong to this type (10). It accounts for 5% of patients with PRP, and it is characterized by diffuse ichthyosiform follicular lesions on the feet, with severe keratoderma, and sclerodermiform palmoplantar lesions, mostly without erythema.

Type VI is associated with HIV infection (17). It is characterized by follicular keratosis, acneiform, nodular and pustular lesions with elongated follicular plugs or lichen spinulosus-type lesions on the face and upper trunk, often with clear symptoms of immune deficiency (10). It significantly differs from other types of PRP; it is refractory to treatment and it has an increasing incidence (4).

The diagnosis of PRP is based on clinical and histological findings (10, 34). Our patients presented

with clinical symptoms of classical PRP at the age of 53 and 69, respectively. Although there are no specific laboratory markers for PRP, all relevant laboratory and other tests were performed to detect the potential trigger factors (10). The test results of both patients were within reference values. Although histological features are not pathognomonic in PRP, they are useful to rule out other possible papulosquamous and erythrodermic disorders (10). In classical adult type, histopathological changes are distinctive, and vary depending on the stage and localization of lesions from which the biopsy is taken (1). It is characterized by hyperkeratosis with alternating ortho- and parakeratosis, focal and confluent hypergranulosis, follicular plugging with perifollicular parakeratosis forming a shoulder effect, short and broad rete ridges, and sparse superficial dermal lymphocytic perivascular infiltration (35). Acantholysis has been reported as an additional histological finding, and together with hypergranulosis, follicular plugs, dilated, but not tortuous dermal capillaries and absence of epidermal pustules, it may help to distinguish pityriasis rubra pilaris from psoriasis (35). Unlike psoriasis, the acanthotic epidermis in PRP is not thinned above the dermal papillae (1). Histopathological findings in type IV, circumscribed PRP differ from those in classical: lamellar hyperkeratosis with unchanged or increased granular layer; marked follicular hyperkeratosis; scarce acanthosis; rare cell infiltration (1). The classical type I PRP was histologically confirmed in both of our patients.

In early stages, many diseases, including PRP, may have similar symptoms, so the differential diagnosis includes a series of dermatoses. In adults they are: contact dermatitis, scabies crustosa, cutaneous T-cell lymphoma, Darier's disease, dermatomyositis, eczema, erythroderma, lichen spinulosus, phrynodermia, psoriasis, pityriasis versicolor, pityriasis lichenoides chronica, pityriasis rosea, pityriasis rosea-like drug eruption, psoriasis, subacute cutaneous lupus erythematosus, sclerodermiform dermatitis, dermatitis seborrhoica, secondary syphilis. In children, differential diagnosis includes: eczema, erythroderma variabilis, Kawasaki disease, lichen spinulosus, nummular dermatitis, phrynodermia (36). Sometimes it is difficult to differentiate these lesions from psoriasis (37). Unlike psoriasis, PRP

has the following features: bimodal age of onset; general state of the patient is good, even in those with erythroderma; the presence of islets of unaffected skin is easy to distinguish from areas of uninvolved skin in psoriatic erythroderma if we bear in mind that "islands of unaffected skin" in PRP do not exceed 1.5 cm in diameter; the primary lesion is papule with a hair in its center with no inclination to peripheral growth and fusion due to skin infiltration, but due to an ongoing erythematous process when diffuse erythroderma is formed; brick-red or carrot-orange color; absence of infiltrates, lichenification, large lamellar scales; absence of onycholysis; palmoplantar hyperkeratosis without infiltration, with yellow-orange discoloration; rare seronegative arthropathy; variable response to methotrexate; hormonal therapy, primarily with corticosteroids, has no favorable effects; pure response to UVB therapy (1, 38).

Regarding complications of PRP, we should rather consider them as various associations of uncertain significance (1). PRP has been reported to be associated with: photosensitivity, increased susceptibility to herpes simplex eye infection, ectropion and vision disorders (39). Our older patient presented with eye irritation and watering; an ophthalmologist was consulted, but the patient did not develop ectropion. PRP is also associated with poor quality of life, depression, insomnia, suicidal ideation (40). Particular attention should be paid to the side effects of drugs used in the treatment of PRP, primarily retinoids (41).

The therapy is very diverse, with different results; treatment of children with PRP should be done with special caution and in most cases include topical agents only. Topical therapy involves the use of different agents such as emollients and keratolytics, creams with urea and lactic acid, corticosteroids, vitamin D analogues (calcipotriol), retinoids, imiquimod 5% (20, 22, 42, 43, 44). In systemic therapy results are unpredictable, although retinoids are widely considered the first-line treatment in the erythrodermic phase; methotrexate has been effective as an alternative or adjunct to oral retinoids but generally is less efficacious in PRP than in psoriasis; success and failure have been reported with cyclosporine, as well as with corticosteroids, high doses of vitamin A, vitamin E, antihistamines, azathioprine, biological agents such as infliximab,

ustekinumab, adalimumab (18, 20, 22, 42, 44-47). Phototherapy (UVB, NB UVB, PUVA) can be effective as monotherapy, or combined with retinoids (48). Treatment of refractory juvenile PRP with synthetic retinoid-analogue bexarotene, has shown good therapeutic effects (49). Tumor necrosis factor alpha (TNF- $\alpha$ ) inhibitors have been used with various success, but their long-term use may cause serious side effects (50, 51). Based on their experience and literature review, Muller et al., (46) found infliximab monotherapy as first-line treatment for adult-onset PRP (type I).

Our first patient was initially treated with systemic corticosteroids, but they were found ineffective. A systemic retinoid was initiated, as well as topical therapy with corticosteroids, emollients and keratolytics, and this treatment resulted in significant improvement. The second patient was treated with systemic corticosteroids with beneficial therapeutic effects.

## Conclusion

We presented two adult males with classical clinical picture of type I PRP. The diagnosis was based on clinical appearance and histological findings, and both had a favorable response to treatment. It is of utmost importance to be familiar with potential triggers of the disease, make early diagnosis, and start proper treatment.

## References

- Judge MR, McLean WHI, Munro CS. Disorders of keratinization. In: Burns T, Breathnach S, Cox N, Griffiths C, editors. Rook's textbook of dermatology. 8<sup>th</sup> ed. Oxford: Blackwell Publishing Ltd; 2010. p. 19.1-19.122.
- Katsambas A, Dessinioti C. Pityriasis rubra pilaris. © 2016 UpToDate, Inc [updated 2016 Jan 4; cited 2016 Feb 5]. Available from: <http://www.uptodate.com/contents/pityriasis-rubra-pilaris>
- Sehgal VN, Srivastava G. (Juvenile) Pityriasis rubra pilaris. Int J Dermatol 2006;45(4):438-46.
- Sehgal VN, Srivastava G, Dogra S. Adult onset pityriasis rubra pilaris. Indian J Dermatol Venereol Leprol 2008;74(4):311-6.
- Taral C. General psoriasis. Desquamation from the parts covered with hair. In: Rayer PA. Theoretical and practical treatise on the diseases of the skin. 2nd ed. London: Baillier; 1835. p. 648-9.
- Devergie MGA. Pityriasis pilaris, maladie de peau non decrite par les dermatologistes. Gazette Hebdomadaire de medecine et chirurgie 1856;3:197-201.

7. Richaud A, Féré C. Etude sur le pityriasis pilaris [dissertation]. Paris: A Parent; 1877.
8. Besnier E. Observation pour servir à l'histoire clinique du Pityriasis rubra pilaire. Ann Dermatol Syphiligr (Paris) 1889;10(ser 2):454-64.
9. De Beurmann, Bith, Heuyer. Pityriasis rubra pilaire familial. Ann Dermatol Syphiligr (Paris) 1910;1(ser 5):606-19. (Note: No initials given in original text).
10. Shenefel PD. Pityriasis rubra pilaris: clinical presentation. Medscape.com [homepage on the Internet]. © 1994-2016 by WebMD LLC [updated 2016 Feb 25; cited 2016 Feb 29]. Available from: <http://reference.medscape.com/article/1107742-clinical>
11. Vijayalakshmi AM, Mallika A. Pityriasis rubra pilaris. Indian Pediatr 2003;40(5):432-3.
12. Vasher M, Smithberger E, Lien MH, Fenske NA. Familial pityriasis rubra pilaris: report of a family and therapeutic response to etanercept. J Drugs Dermatol 2010;9(7):844-50.
13. Griffiths WA. Pityriasis rubra pilaris. Clin Exp Dermatol 1980;5(1):105-12.
14. Larregue M, Champion R, Bressieux JM, Laidet B, Lorette G. Acute pityriasis rubra pilaris in the child. Apropos of 4 cases. Ann Dermatol Venereol 1983;110(3):221-8.
15. Ferrandiz-Pullido C, Bartralot R, Bassas P, Bodet D, Repiso T, Aparicio G, et al. Acute postinfectious pityriasis rubra pilaris: a superantigen-mediated dermatosis. Actas Dermatosifiliogr 2009;100(8):706-9.
16. Piampongsant T, Akaraphant R. Pityriasis rubra pilaris: a new proposed classification. Clin Exp Dermatol 1994;19(2):134-8.
17. Miralles ES, Nufiez M, De Las Heras ME, Pérez B, Moreno R, Ledo A. Pityriasis rubra pilaris and human immunodeficiency virus. Br J Dermatol 1995;133(6):990-3.
18. Klein A, Landthaler M, Karrer S. Pityriasis rubra pilaris: a review of diagnosis and treatment. Am J Clin Dermatol 2010;11(3):157-70.
19. Betto P, Vassilopoulou A, Colombari R, Veller-Fornasa C. Acute juvenile pityriasis rubra pilaris: a case report after mononucleosis infection. G Ital Dermatol Venereol 2008;143(4):271-3.
20. Chowdhary M, Davila U, Cohen DJ. Ustekinumab as an alternative treatment option for chronic pityriasis rubra pilaris. Case Rep Dermatol 2015;7(1):46-50.
21. Kawara S, Miyake M, Oiso N, Kawada A. Pityriasis rubra pilaris with preceding cytomegalovirus infection. Dermatology 2009;219(4):350-2.
22. Kivi R, Kinman T. Pityriasis rubra pilaris. Healthline.com © 2005 - 2016 Healthline Media. [cited 2016 Feb 29]. Available from: <http://www.healthline.com/health/pityriasis-rubra-pilaris#Overview1>
23. Solanki LS, Srivastava N, Singh S. Superantigens: a brief review with special emphasis on dermatologic diseases. Dermatol Online J 2008;14(2):3.
24. Ertam I, Sezgin AO, Kasandi A, Dereli T, Unal I. A case of juvenile pityriasis rubra pilaris: could varicella be an aetiological agent? Clin Exp Dermatol 2009;34(8):e1012-3.
25. Naciri Bennani B, Cheikh Rouhou H, Waton J, Cuny JE, Bassegoda G, Trechot P, et al. Pityriasis rubra pilaris after vaccination. Ann Dermatol Venereol 2011;138(11):753-6.
26. Weismann K. A 12-year-old girl with a scaly papular rash. Forum for Nord Derm Ven 2010;15(2):54-5.
27. De D, Dogra S, Narang T, Radotra BD, Kanwar AJ. Pityriasis rubra pilaris in a HIV- positive patient (Type 6 PRP). Skinmed 2008;7(1):47-50.
28. Fuchs-Telem D, Sarig O, van Steensel MA, Isakov O, Israeli S, Nousbeck J, et al. Familial pityriasis rubra pilaris is caused by mutations in CARD14. Am J Hum Genet 2012;91(1):163-70.
29. Jordan CT, Cao L, Roberson ED, Pierson KC, Yang CF, Joyce CE, et al. PSORS2 is due to mutations in CARD14. Am J Hum Genet 2012;90(5):784-95.
30. Martinez Calixto LE, Suresh L, Matsumura E, Aguiere A, Radfar L. Oral pityriasis rubra pilaris. Oral Surg Oral Med Oral Pathol Oral Radiol Endod 2006;101(5):604-7.
31. Martin Callizo C, Molinero Caturla J, Sanchez Sanchez J, Penin Mosquera RM. Scarring alopecia in classic adult type I pityriasis rubra pilaris. Actas Dermosifiliogr 2014;105(10):955-7.
32. Abbott RA, Griffiths WA. Pityriasis rubra pilaris type I spontaneously resolving after 20 years. Clin Exp Dermatol 2009;34(3):378-9.
33. Arnold AW, Buechner SA. Circumscribed juvenile pityriasis rubra pilaris. J Eur Acad Dermatol Venereol 2004;8(6):705-7.
34. Yang CC, Shin IH, Lin WL, Yu YS, Chiu HC, Huang PH, et al. Juvenile pityriasis rubra pilaris: report of 28 cases in Taiwan. J Am Acad Dermatol 2008;59(6):943-8.
35. Mobini N, Toussaint S, Kamino H. Noninfectious erythematous, papular, and squamous disease. In: Elder DE, Elenitas R, Johnson B, Murphy G, editors. Lever's histopathology of the skin. 9<sup>th</sup>ed. Philadelphia: Lippincott Williams & Wilkins; 2005. p. 179-214.
36. Jackson S, Nesbitt LT. Differential diagnosis in dermatology for the dermatologists. 2<sup>nd</sup> ed. Berlin, Heidelberg: Springer; 2012.
37. Koley S, Choudhary S, Salodkar A, Sarkar J, Choudhary M. Circumscribed juvenile type pityriasis rubra pilaris (type 4): are we missing them? Journal of Pakistan Association of Dermatologists 2010;20:98-102.
38. Kubanov A, Gallyamova Y. Diagnosis and treatment of pityriasis rubra pilaris. Serbian Journal of Dermatology and Venereology 2014;6(4):167-73.
39. Kitzmann AS, Goins KM, Syed NA, Wagoner MD. Bilateral herpes simplex keratitis with unilateral secondary bacterial keratitis and corneal perforation in a patient with pityriasis rubra pilaris. Cornea 2008;27(10):1212-4.
40. Word AP, Patel M, Menter AM. A novel case of recalcitrant juvenile pityriasis rubra pilaris with response to bexarotene. J Clin Exp Dermatol Res 2011;2(7):131.
41. Mattox AR, Chappell JA, Hurley MY. New-onset vitiligo during long-term, stable infliximab treatment of pityriasis rubra pilaris. J Drug Dermatol 2013;12(2):217-9.
42. Ivanova K, Itin P, Haesemann P. Pityriasis rubra pilaris: treatment with biologics - a new promising therapy? Dermatology 2012;224(2):120-5.
43. Di Stefani A, Galluzzo M, Talamonti M, Chiroccozi A, Contanzo A, Chimenti S. Long-term ustekinumab treatment for refractory type I pityriasis rubra pilaris. J Dermatol Case Rep 2013;7(1):5-9.
44. Lombardi V, Rossi MM, Minvielle AI. Pityriasis rubra pilaris. Arch Argent Dermatol 2013;63(6):254-62.
45. Gajinov ZT, Matić MB, Đuran VD, Vučković N, Prcić ST,

- Vujanović LM. Drug-related pityriasis rubra pilaris with acantholysis. *Vojnosanit Pregl* 2013;70(9):871-3.
46. Muller H, Gatringer C, Zelger B, Hopfl R, Eisendle K. Infliximab monotherapy as first-line treatment for adult-onset pityriasis rubra pilaris: case report and review of the literature on biologic therapy. *J Am Acad Dermatol* 2008;59(5 Suppl):S65-70.
47. Amann PM, Susic M, Gluder F, Berger H, Krapf W, Loeffler H. Alitretinoin (9-cis retinoic acid) is effective against pityriasis rubra pilaris: a retrospective study. *Acta Derm Venereol* 2015;95(3):329-31.
48. Vergilis-Kalner IJ, Mann DJ, Wassermann J, Petronić-Rosić V, Tsoukas MM. Pityriasis rubra pilaris sensitive to narrow band-ultraviolet B light therapy. *J Drugs Dermatol* 2009;8(3):270-3.
49. Bexaroten. Flexicon.doccheck.com [homepage on the Internet]. ©2016 DocCheck Medical Services GmbH. [cited 2016 Feb 28]. Available from: <http://flexicon.doccheck.com/de/Bexaroten>
50. Petrof G, Almaani N, Archer CB, Griffiths WA, Smith CH. A systematic review of the literature on the treatment of pityriasis rubra pilaris type 1 with TNF-antagonists. *J Eur Acad Dermatol Venereol* 2013;27(1):e131-5.
51. Eastham AB, Femia AN, Qureshi A, Vleugels RA. Treatment options for pityriasis rubra pilaris including biologic agents: a retrospective analysis from an academic medical center. *JAMA Dermatol* 2014;150(1):92-4.

## Abbreviations

- PRP - pityriasis rubra pilaris
- HIV - human immunodeficiency virus
- NF-kB – nuclear factor-kappa B
- SSSS - staphylococcal scalded skin syndrome
- UVB - ultraviolet B
- NB UVB - narrow-band ultraviolet B
- PUVA - psoralen and ultraviolet A
- TNF- $\alpha$  - tumor necrosis factor alpha

# Pityriasis rubra pilaris: prikaz dva slučaja i pregled literature

## Sažetak

Uvod. *Pityriasis rubra pilaris* (PRP) (sinonimi *lichen ruber pilaris*, *lichen ruber acuminatus*, Divergijeva (*Devergie*) bolest jeste idiopatska inflamatorna i hiperproliferativna dermatozna koju karakterišu: folikularne hiperkeratotične papule grupisane u široke eritematozne plaže, između kojih se nalaze ostrvca neizmenjene kože, palmoplantarne keratodermija, difuzne skvame u kosmatom delu glave i, često, progresivna eksfolijativna eritrodermija.

Bolest se retko registruje u Americi – jedan oboleli na 3 500-5 000 novoregistrovanih slučajeva dermatoloških oboljenja među pacijentima koji se javljaju na pregled dermatologu. Kod odraslih bolest se javlja podjenako često kod oba pola, dok je kod dece češće kod dečaka (odnos dečaka prema devojčicama je 3 : 2). Obolevaju pripadnici svih rasa, nešto ređe crne rase. Iako se PRP može javiti u bilo kom periodu života, najčešće započinje u prvoj, drugoj, petoj ili šestoj dekadi. Najčešće su to sporadični stečeni slučajevi, dok je pojava PRP među pripadnicima iste porodice posledica najverovatnije transplacentarnog prenošenja, ređe autozomno dominantnog, autozomno recessivnog, ili nasleđivanja vezanog za X hromozom.

Zbog razlika u vremenu početka bolesti, kliničkom toku, morfologiji i prognozi, Grifits (*Griffiths*)

je 1980. godine izvršio klasifikaciju PRP na pet tipova: dva tipa kod odraslih (klasični i atipični) i tri juvenilna tipa (klasični, cirkumskriptni i atipični). Larege (*Larregue*) i saradnici su 1983. godine opisali novu varijantu kao podtip tipa III, akutni ili postinfekcioni juvenilni PRP, što se retko navodi u literaturi. Karakteristike ovog tipa su: a) odsustvo porodičnog javljanja; b) početak u detinjstvu, posle prve godine života; c) prisustvo prethodne infekcije; d) skarlatiniformni eritem, sa kasnjom pojmom folikularnih papula; e) nema laboratorijskih abnormalnosti, sem onih u vezi sa infektivnim procesom; f) klinički sličan klasičnom juvenilnom tipu; g) akutni tok sa dobrom prognozom, mada rezolucija može biti spora, ali bez tendencije ponovnog javljanja.

*Piamphongsant* i *Akaraphant* su 1994. godine predložili novu klasifikaciju oboljenja na osnovu analize 168 pacijenata sa PRP koja razlikuje sledeća četiri tipa PRP na osnovu kliničkog izgleda promena:

1. eritematozni zadebljali plakovi na dlanovima i tabanima sa širenjem na dorzopalmarne i plantarne zglobove;
2. eritemoskvamozni plakovi na kolenima i laktovima;
3. eritemoskvamozni plakovi koji zahvataju široke areale na trupu, bez generalizacije;
4. eksfolijativna eritrodermija udružena sa difuznim

folikularnim čepovima. U praksi je međutim i dalje aktuelna podela Grifitsa na pet tipova, kojima je 1995. godine dodat i šesti tip: PRP udružen sa infekcijom virusom humane imunodeficijencije (HIV) koji se od ostalih tipova razlikuje po kliničkoj slici i lošoj prognozi.

Prikaz slučaja. Slučaj 1. Bolesnik mušog pola, starosti 53 godine, po zanimanju zemljoradnik, sa uputnom dijagnozom eritrodermije, primljen je na bolničko lečenje zbog promena na koži, koje su počele 15 dana ranije sa crvenilom i svrabom na kosmatom delu glave, a ubrzo su se proširile na čitavo telo. Lična i porodična anamneza bile su bez osobnosti; dermatološki pregled je otkrio: na koži čitavog tela, naročito ruku i nogu, pojedinačne i većim delom slivene intenzivno eritematozne plaze prekrivene tankim beličastim slabo adherentnim skvamama, sa ostrvcima neizmenjene kože između njih (Slika 1); na koži lica i kapilicijuma eritem sa sitnom brašnastom deskvamacijom; na šakama i stopalima edemi, palmoplantarne hiperkeratoze voštanog izgleda, sa plićim ragadama i krupnom lameloznom deskvamacijom, naročito izraženom na dlanovima (Slika 2). U laboratorijskim nalazima, osim lako povišenih nivoa holesterola i triglicerida u serumu, svi ostali relevanti laboratorijski nalazi bili su u granicama normale. Histopatološki pregled eritematozne lerzije: u epidermisu umerena do jače izražena ortokeratoza i alternativna parakeratoza, blaga akantoza sa plitkim i širokim grebenima; u papilama i subpapilarno perivaskularno prisutan oskudan nespecifičan infiltrat sastavljen pretežno od limfocita (Slika 3). Posle sistemske kortikosteroidne terapije u prvih 15 dana, koja je dala početno poboljšanje, u terapiju je uključen acitretin u dozi od 75 mg dnevno, sa postepenim smanjivanjem na 25 mg dnevno; u lokalnoj terapiji primjenjeni su kortikosteroizi, emolijensi i keratolitici. Bolesnik je otpušten na kućno lečenje znatno poboljšanog stanja kože.

Slučaj 2. Osoba muškog pola, stara 70 godina, po zanimanju penzioner, sa uputnom dijagnozom eritrodermije, primljen je na bolničko lečenje zbog promena na koži koje su počele 6 meseci ranije i to na koži desnog obraza u vidu crvenila i svrabu, sa kasnjim perutanjem. Promene su zatim zahvatile kožu na grudima, trbuhu, ramenima i ledima, uz jak

osećaj svraba. Skoro od samog početka bolesti nastale su promene na dlanovima, tabanima i noktima u vidu zadebljanja i bolne osetljivosti. Mesec dana pred prijem u bolnicu, javio se osećaj pečenja u očima i „slepjenost“ očnih kapaka u jutarnjim časovima nakon buđenja. Lečen je ambulantno bez znatnijeg uspeha, a kada su se promene proširile na čitavo telo, pola godine od početka bolesti, upućen je na hospitalno ispitivanje i lečenje. Osim podatka o povišenom krvnom pritisku, lična i porodična anamneza bile su bez relevantnih osobnosti; dermatološki pregled je otkrio: na koži prednje strane grudnog koša i trbuha folikularne eritematozne papule veličine čiodine glave, pojedinačne i slivene, sa beličastim pitijaziformnim skvamama (Slika 4); na koži lica, vrata, leđa, ruku i nogu difuzno zadebljanje neravne površine crvenonaranđaste boje, prekriveno beličastim skvamama, sa ostrvcima zdrave kože (Slika 5); na koži oba dlana i tabana difuzno zadebljanje, žučkastosmeđe prebojeno – voštanog izgleda (Slika 6); u distalnim trećinama nokatnih ploča na prstima ruku i nogu žučkasobeličasto prebojena zadebljanja, sa uzdužnim grebenima i subungvalnom hiperkeratozom. Svi relevantni laboratorijski nalazi bili su u granicama normale. Histopatološki pregled folikularne papule: folikul dlake dilatiran, ispunjen ortokeratinskim čepom; dlaka je prisutna, ali redukovani volumen (Slika 7); perifolikularna parakeratoza; oskudni limfocitni perifolikularni infiltrat. Lečenje je započeto sa parenteralnom primenom metilprednizona, u početnoj dozi od 80 mg dnevno, uz postepeno smanjivanje dnevne doze, i sistemskom primenom antihistaminika; u lokalnoj terapiji primjenjeni su kortikosteroidi, emolijensi i keratolitici; pregledom oftalmologa postavljena je dijagnoza blefarokonjunktivita, a lečenje je sprovedeno rastvorom borne kiseline 3%, u vidu kapi za oči i aplikacijom hloramfenikol masti za oči. Bolesnik je otpušten na kućno lečenje u znatno poboljšanom stanju: redukovani eritem, deskvamacija i infiltracija naročito kože na dlanovima i tabanima. Diskusija. *Pityriasis rubra pilaris* je retka u osnovi heterogena dermatoza sa nejasnom etiopatogenezom. Promene na koži su rezultat hiperproliferacije keratinocita u epidermisu i inflamacije u dermisu. Pored genetske predispozicije, različiti infektivni, endogeni i egzogeni ekološki faktori, npr.

nedostatak/disfunkcija A vitamina, autoimunski neoplazijski, traumatski činioci opisani su kao mogući pokretači PRP ali njihova uloga nije sa sigurnošću dokazana. Tako je dokazano odsustvo korelacije između deficijencije vitamina A i PRP, a potencijalni etiološki značaj neadekvatnog transporta vitamina A usled nedostatka retinol binding proteina, zahteva dalju proveru. Prema Nacionalnoj organizaciji za retke bolesti, PRP može nastati zbog abnormalnosti u načinu na koji telo procesuira vitamin A. U literaturi su opisani slučajevi PRP, kojima je prethodila infekcija gornjih respiratornih puteva, kod dece najčešće izazvane streptokokom (sa superantigenom u ulozi pokretača), virusom varičele, citomegalovirusom, *Epstein Barr* virusom, posle difterija-tetanus-polio vakcinacije, vakcinacije protiv gripe, posle vakcinacije ROR (fr. *rougeole-oreillons-rubéole*) vakcinom protiv morbila, parotitisa i rubeole. Posebno su opisani slučajevi udruženi sa infekcijom HIV-om. Pretpostavlja se da infekcija kao i ostali nabrojani činioci imaju ulogu pokretača oboljenja tako što pokreću aberantni celularni imunski odgovor. Odsustvo prodromalnih simptoma kod oba naša pacijenta kao i kod većine ostalih slučajeva opisanih u literaturi, ne isključuju mogućnost postojanja asimptomatskog oboljenja u ulozi pokretača PRP.

Osim stečenih, sporadičnih slučajeva, opisano je i porodično javljanje PRP, sa najčešće autozomno dominantnim načinom nasleđivanja. Kod nekoliko porodica nađene su mutacije CARD 14 gena na hromozomu 17q25 koji reguliše aktivaciju *nuklearnog faktora kapa B* (NF- $\kappa$ B), a preko njega reguliše se aktivnost multiplih gena, uključujući gene koji kontrolišu imunske i inflamatorne reakcije. Mutacije CARD 14 gena dovode do prevelike aktivacije NF- $\kappa$ B signalnog puta što izaziva aberantni inflamatorni odgovor. Podaci dobijeni u skorije vreme pokazuju da je autozomno-dominantna PRP alelski povezana sa porodičnom psorijazom, koju takođe mogu izazvati mutacije u CARD14 genu.

Promenama na koži, na noktima, mukoznim membranama i očima može da se manifestuje PRP. Na koži su tipični narandžastocrveni ili crvenkasto prebojeni skvamozni plakovi sa oštrim ivicama, između kojih se nalaze ostrvca neizmenjene kože koja po većini ne prelaze 1,5 cm u dijametru. Na

noktima se može registrovati distalna žućkasto-smeđa diskoloracija, subungvalna hiperkeratoza, longitudinalne brazde, zadebljale nokatne ploče i hemoragije. Promene na mukoznim membranama su u vidu beličastih plakova, sivobelih papula ili plakova, eritema ili čak erozija na sluzokoži usta. Kao komplikacije na očima mogu nastati ektropion, nejasan vid i suvoća očiju.

Prema klasifikaciji Grifitsa koja je u opticaju i opšte korišćena, dati su preciznije opisi naznačenih tipova. Tip I je klasični tip koji se javlja kod odraslih i prisutan je kod 50% do 55% svih obolelih. Tip II je atipičan, javlja se u oko 5% pacijenata, praćen je izraženom deskvamacijom nekada psorijaziformnog izgleda, ali nikada ne prelazi u psorijazu. Tip III je klasični juvenilni tip; javlja se kod 10% od svih pacijenata sa PRP, ima istu kliničku sliku kao tip I, ali se javlja u prve dve godine života i ima povoljniji tok nego kod odraslih. U početku, klinički podseća na superantigenom izazvana oboljenja: šarlah, toksični šok sindrom i *Morbus Kawasaki*. Uobičajene karakteristike su malinast jezik, sjajne ispucale usne, fleksuralni (posebno perinealni) eritem koji prati ljuštenje, palmoplantarne eriteme i generalizovani osip, dok se promene klasične PRP javljaju danima ili nedeljama kasnije. Tip IV je cirkumskriptni juvenilni tip koji se javlja kod prepubertetske dece i mlađih odraslih osoba. Nastaje kod 25% od svih bolesnika sa PRP. Karakterisu ga oštro ograničene skvamozne plaže folikularne hiperkeratoze i eritema na kolenima i laktovima. Tip V je atipična juvenilna generalizovana hronična forma. Najveći broj slučajeva PRP sa familijarnim javljanjem pripada ovom tipu. Nastaje kod 5% obolelih od PRP. Karakterisu ga difuzne folikularne lezije ihtioziformnog izgleda na nogama, sa značajnom keratodermijom, sklerodermiformnim promenama na palmarnim i plantarnim regijama i neretko eritem. Tip VI je udružen sa infekcijom HIV-om: promene su na licu i gornjem delu trupa u vidu folikularne keratoze, akneiformnih lezija nodularnih i pustuloznih, sa elongiranim folikularnim čepovima, lezijama sličnim lihen spinulozusu i često naglašenim znacima imunodeficijencije. Signifikantno se razlikuje od drugih tipova, refrakteran je na terapiju a incidencija mu je u porastu (4).

Dijagnoza PRP se postavlja na osnovu kliničkog

i patohistološkog nalaza. Kod naših pacijenata bolest je počela u 53. i 69. godini i manifestovala se kao klasični I tip PRP. Iako do sada nisu utvrđeni specifični laboratorijski markeri koji bi imali dijagnostički značaj, uradili smo sve relevantne laboratorijske i ostale analize radi otkrivanja/isključenja mogućih faktora okidača. Ni kod jednog od naša dva pacijenata nije bilo bitnih odstupanja od referalnih vrednosti relevantnih laboratorijskih analiza.

Histološke karakteristike nisu patognomonične u PRP, ali mogu da omoguće razlikovanje PRP od drugih papuloskvamoznih i eritematoznih dermatoz. Kod klasičnog tipa kod odraslih, patohistološke promene su upadljive, i razlikuju se prema stepenu bolesti i lokalizaciji promena sa kojih je uzeta biopsija. Karakteristična je hiperkeratoza sa naizmeničnom orto i parakeratozom, fokalna i konfluentna hipergranuloza, folikularni keratinski čepovi sa perifolikularnom parakeratozom, plitki a široki grebeni, limfocitna papilarna i subpapilarna infiltracija. Kao dodatna promena može se registrovati akantoliza, koja zajedno sa hipergranulozom, folikularnim čepovima, dilatiranim ali neizuvijanim dermalnim kapilarima i odsustvom epidermalnih pustula, omogućavaju diferencijalnu dijagnozu PRP u odnosu na psorijazu. Za razliku od psorijaze, akantotičan epidermis u PRP nije suprapilarno istanjen.

Za razliku od psorijaze PRP se odlikuje sledećim karakteristikama: doba javljanja je bimodalno; opšte stanje pacijenata je dobro, čak i kod eritrodermijskog oblika; prisustvo ostrvaca klinički nepromenjene kože čiji dijametar je manji od 1,5 cm; primarna lezija je papula iz čijeg centra izrasta dlaka i koja ne pokazuje tendenciju širenja putem infiltracije konfluiranja već putem eritemske deskvamacije; narandžasta boja se poredi sa bojom cigle, odnosno mrkve; odsustvo infiltrata, lichenifikacije, velikih lamelarnih skvama; odsustvo oniholize; palmoplantarna hiperkeratoza bez infiltracije, sa žučkastonarandžastom prebojenošću; seronegativna artropatija je retko prisutna; odgovor na metotreksat varijabilan; hormonska terapija, u prvom redu kortikosteroidima, ostaje bez željenog efekta; slab odgovor na UVB fototerapiju. Klasični tip I oboljenja potvrđen je patohistološki kod oba naša pacijenta.

Komplikacije kod PRP se mogu pre smatrati udruženim stanjima, komorbiditetima, a ne komplikacijama u užem smislu te reči. Opisani su slučajevi PRP udruženi sa povećanom predispozicijom za herpes simpleks infekciju oka, ektropion i smetnje sa vidom: kod našeg starijeg pacijenta manifestovali su se simptomi u vidu peckanja u očima i vlaženja, zbog čega je konsultovan oftalmolog, ali se nije razvio ektropion. Takođe može doći do znatnog pogoršanja kvaliteta života, sa depresijom, insomnjom, suicidnim idejama. Posebno treba obratiti pažnju na neželjena dejstva lekova koji se primenjuju za lečenje PRP, u prvom redu retinoida.

Terapija može biti veoma raznovrsna sa nepredvidim rezultatima; kod dece treba biti oprezan i uglavnom primenjivati lokalnu terapiju. Lokalna terapija podrazumeva primenu agenasa kao što su: emolijensi i keratolitici, kreme sa ureom i mlečnom kiselinom, kortikosteroidi, analozi D vitamina (kalcipotriol), retinoidi, imikvimod 5%. Krajnji efekat sistemske terapije je nepredvidiv iako se retinoidi smatraju lekovima prvog izbora za lečenje PRP naročito u eritrodermijskoj fazi oboljenja; metotreksat može predstavljati alternative ili dodatak retinoidima, ali je njegova efikasnost kod PRP manja nego kod psorijaze; uspešna/neuspešna se pokazala i primena ciklosporina, kortikosteroida, visokih doza vitamina A i D, antihistaminika, azatioprina, bioloških lekova kao što su infliksimab, ustekinumab, adalimumab. Fototerapija (UVB, NB UVB, PUVA) može dati rezultate kao monoterapija ili u kombinaciji sa retinoidima. Lečenjem refrakterne juvenilne PRP sa abeksarotenom, sintetskim retinoid-analogom, postignut je dobar terapijski efekat. Inhibitori tumorske nekroze faktor alfa (TNF- $\alpha$ ) upotrebljeni su sa različitim uspehom, ali njihova dugotrajna upotreba može dovesti do značajnih sporednih efekata. Miler (*Müller*) i saradnici, na osnovu svojih iskustava i pregledane literature, zastupaju stav da je monoterapija infliksimabom prva linija lečenja PRP kod odraslih (I tip).

U prvom slučaju opisanom u ovom radu, posle početne primene sistemskih kortikosteroida koji nisu pružili željeni efekat, uključen je sistemski retinoid nakon čega je uz lokalnu terapiju kortikosteroidima, emolijensima i keratoliticama došlo do značajnog poboljšanja; u drugom slučaju je povoljan terapijski

efekat postignut već nakon početne primene sistemskih kortikosteroida.

Zaključak. Prikazali smo dve odrasle muške osobe sa klasičnom kliničkom slikom PRP tip I, kod kojih je dijagnoza potavljena na osnovu kliničkog izgleda i

patohistološkog nalaza i koje su povoljno reagovale na primjenju terapiju. Izuzetno je važno poznavati mogućnost dejstva raznih mogućih okidača bolesti, na vreme postaviti dijagnozu i započeti adekvatno lečenje.

## Ključne reči

Pityriasis rubra pilaris + dijagnoza + klasifikacija + terapija; Diferencijalna dijagnoza; Prikazi slučajeva; Dermatološki agensi; Ishod terapije; Pregled literature