

# HELMINTHOLOGIA, 56, 1: 75 - 80, 2019

# **Research Note**

# Is Amphiorchis (Digenea: Spirorchiidae) an exclusive parasite of sea turtles?

## E. PALUMBO<sup>1\*</sup>, M. R. WERNECK<sup>2</sup>, J. I. DIAZ<sup>1</sup>

<sup>1</sup>Centro de Estudios Parasitológicos y de Vectores (CEPAVE), FCNyM, UNLP, CONICET, Boulevard 120 s/n e/61 y 62, 1900 La Plata, Argentina. \*E-mail: *epalumbo@cepave.edu.ar*, <sup>2</sup>BW Veterinary Consulting. Estrada RJ 102, Km 12, Praia Seca, Araruama, RJ Zip code (CEP) 28970-000, Brazil

Article info	Summary
Received November 14, 2018 Accepted December 12, 2018	The side-necked turtle <i>Hydromedusa tectifera</i> commonly inhabits the tributary streams of the Rio de La Plata and occasionally is found in brackish waters within the estuary of the Rio de La Plata. Few studies have been conducted on its parasitic fauna, especially in Argentina. In the present work <i>Amphiorchis</i> sp. is registered for the first time in a freshwater turtle, expanding the knowledge about the specificity of the genus that until now was considered inhabiting only marine turtles. <b>Keywords:</b> <i>Amphiorchis</i> ; Argentina; Diplostomida; Freshwater turtles; <i>Hydromedusa tectifera</i> ; Platy-helminthes; Sea Turtles; Spirorchiidae; South America; Trematoda

#### Introduction

Spirorchiid trematodes are parasites of freshwater and marine turtles inhabiting the circulatory and lymphatic system. The infection by members of this family may resulted in severe tissue damage in the form of inflamatory granulomatous reactions due eggs deposition in the bloodstream and accumulated in various tissues can lead the animal to death (Santoro et al., 2017). Among Spirorchiidae, *Amphiorchis* Price, 1934 is composed of seven valid species parasites exclusively of sea turtles. Species if this genus have been parasitizing heart, lung and circulatory system of green turtle *Chelonia mydas* L. and hawksbill turtle *Eretmochelys imbricata* L. (see Table 1).

Life cycles of spirorchiid are known for freshwater species (i.e. Turner and Corkum, 1977), whereas little is known for marine species of *Amphiorchis* having only one record for turtles in captivity in which gasteropods (Vermetidae) act has intermediate hosts from which the cercariae are released and actively infect their definitive host, the sea turtle *Caretta caretta* (Cribb et al., 2017).

In the present work Amphiorchis sp. is registered for the first

time in a freshwater turtle, the side-necked turtle *Hydromedusa tectifera* Cope, 1870 in Argentina, expanding the knowledge about the specificity of the genus that to date has been considered inhabiting only marine turtles.

#### **Material and Methods**

In November 2017, a carcass of a road-killed side-necked turtle with evidence of multiple shell fractures found on a road near Martin stream (34°55′42″S, 58°03′30″W, datum: WGS84), Buenos Aires province, Argentina. The turtle was placed in a recipient containing 10 % formalin solution for further analysis in the laboratory. The viscera were observed under the stereomicroscope (Leica M60®) in search of cysts or lesions in the tissue and then with the help of tweezers and scissors the content was examined in search of parasites. The parasites found were collected and preserved in 70 % ethanol.

Digeneans were stained with hydrochloric carmine, dehydrated in a graded ethanol series, cleared in eugenol, and mounted in natural Canada balsam for their morphological study using a polarizing

<sup>\* -</sup> corresponding author

Host	Species	Locality	Reference
Chelonia mydas	A. amphiorchis	USA	Price (1934)
	A. indicus	India	Gupta and Mehrotra (1981)
		Brazil	Werneck and Silva (2013)
	A. solus	India	Simha and Chattopadhyaya (1970)
		Costa Rica	Santoro et al. (2006; 2007)
		Brazil	Werneck et al. (2008); Werneck and Medeiros (2016
	A. stacyi	USA	Werneck and Greiner (2018)
Eretmochelys imbricata	A. amphiorchis	Puerto Rico	Fischthal and Acholonu (1976)
	A. caborojoensis	Puerto Rico	Fischthal and Acholonu (1976); Dyer et al. (1995)
		Brazil	Werneck et al. (2008); Dutra et al. (2012)
	A. indicum	India	Simha and Chattopadhyaya (1978)
	A. lateralis	Japan	Oguro (1938)
Hydromedusa tectifera	Amphiorchis sp.	Argentina	Present report

Table 1. Hosts and localities of Amphiorchis species reported in the literature.

microscope (Olympus BX51®). The drawings were made with the aid of a camera lucida. Measurements are given in micrometers unless otherwise indicated. Additionally, photographs were taken with a Q-Imaging Go-3 digital camera. Specimens were deposited in the Helminthological Collection of the Museo de La Plata MLP-He 7505. The analyzed host was deposited in the Herpetological Collection of the Museo de La Plata, number R-6514. The field study was carried out under permission issued by Dirección de Flora y Fauna of the Buenos Aires Province (Disp. 69/2016). The turtle were cared in accordance with the Guidelines for use of live amphibians and reptiles in field and laboratory research.

Taxonomic keys and specific literature were used for morphological identification and morphometric comparisons, respectively (Price, 1934; Oguro, 1938; Simha & Chattopadhyaya, 1970, 1978; Fischthal & Acholonu, 1976; Gupta & Mehrotra, 1981; Platt, 2002; Werneck & Greiner, 2018). Specimens here found were determined by comparison with available voucher specimens collected by one of the authors of this manuscript (M. Werneck). Those specimens included *A. caborojoensis* (Helminthological Collection of the Biosciences Institute (CHIBB), numbers: 1392, 1406 and 6211), *A. solus* (CHIBB, numbers: 4044 and 7843), *A. indicus* (CHIBB, numbers: 4046, 4048, 4991 and 4995) and *A. stacyi* (U.S. National Parasite Collection, number: 1482618) (Werneck et al. 2008, 2011; Dutra et al. 2012; Werneck & Silva 2013; Werneck & Medeiros 2016; Werneck & Greiner 2018).

## Results

Two trematode specimens identified as "*Amphiorchis* sp." were recovered from the duodenum and are described below.

Spirorchiidae Stunkard, 1921

Amphiorchis Price, 1934

Amphiorchis sp. (measures based on a single intact specimen) (Figs. 1, 2)

Body thin and elongate 1.37 mm long by 166 wide, posterior end rounded; oral sucker terminal and large, 61 long by 48 wide; ventral sucker not observed; esophagus 440 long, sinuous, bifurcating in two caeca just posterior to the beginning of the vitelline follicles; left caeca (745) longer than right caeca (679); testes in tandem, large with few lobes, oval in shape, occupying the intracaecal area; anterior testis 94 long by 69 wide, between caecal bifurcation and external seminal vesicle, posterior testis 115 long by 66 wide, located between the ovary and end of caeca; ovary with few lobes, 94 long by 60 wide, occupying the area between the testes, closer to the posterior testis; external seminal vesicle small and oval-shaped, 37 long by 57 wide, just posterior to the anterior testis; cirrus sac between the testes, enclosing an internal seminal vesicle, prostatic cells and cirrus; genital pore diestral to the ovary; vitellarium formed by large rounded follicles occupying both the intracaecal and extracaecal areas, the fields start before the caecal bifurcation extending to near the end of body and are

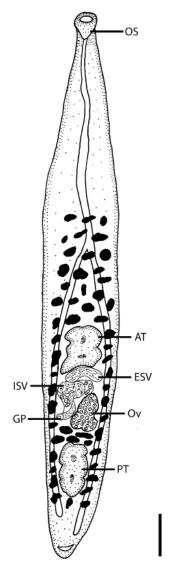

Fig. 1. Schematic illustration of *Amphiorchis* sp. **OS:** Oral sucker, **AT:** Anterior testis, **ESV:** External seminal vesicle, **ISV:** Internal seminal vesicle, **OV:** Ovary, **GP:** Genital pore, **PT:** Posterior testis. Scale bar 50µm.

ventral to the caeca; not eggs observed.

New host: Hydromedusa tectifera Cope, 1870

New locality: Martin Stream (34°55'42" S, 58°03'30" W, datum: WGS84), Buenos Aires, Argentina

#### Location: duodenum

Although we have observed significant differences with the seven previously identified species of the genus (see discussion below) we prefer to maintain a more conservative description regarding a possible new species, for the following reasons: I) few specimens found, which does not guarantee an adequate analysis in the description of a new species, although some species have been described based on few specimens before, and some others are still completely lost scientifically (e.g. *A. lateralis, A. indicum*); II) it was not possible performs the genetic analysis of the present



Fig. 2. Microphotograph of Amphiorchis sp. Scale bar 200 µm.

specimens due to the previous fixation of the host, although genetic analyses of *Amphiorchis* species are scarce and only few 28S ribosomal RNA sequences of undetermined *Amphiorchis* spp. exist in GenBank (see Cribb *et al.*, 2016).

In this way we prefer to identify the two specimens found only at the genus level and being described in this note as *Amphiorchis* sp.

#### Remarks

Amphiorchis sp. differs from A. amphiorchis, A. caborojoensis, A. indicus and A. lateralis by the presence of a longer esophagus occupying the first third of body. Also, it can be distinguished by A. amphiorchis, A. caborojoensis and A. solus by having lobed testes. Additionally, differs from A. solus and A. caborojoensis for not having a caeca loop and a constriction at level of acetabulum.

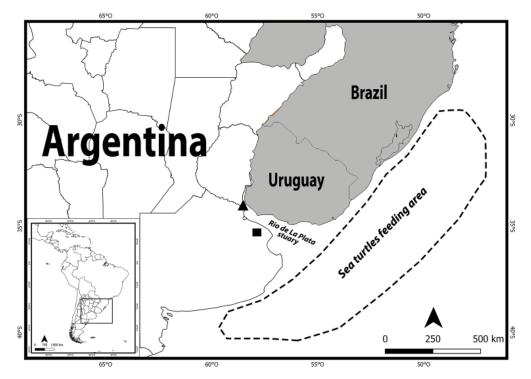

Fig. 3. South America map showing the new record of Amphiorchis sp. (black square), the record of Dermochelys coriacea within the estuary of the Rio de la Plata (black triangle), the estuary of the Rio de la Plata, and the feeding area of the marine turtles.

In addition, in the present specimens the vitellaria occupies both intracaecal and extracaecal fields in almost entire body, whereas in A. amphiorchis it is extracaecal after the posterior testicle (Price, 1934). Amphiorchis sp. differs from A. lateralis because caeca ends asymmetrically whereas they end symmetrically in A. lateralis (Oguro, 1938). The caeca extends beyond the testes in Amphiorchis sp. whereas they end immediately after the posterior testicle in A. solus (Simha & Chattopadhyaya, 1970). Present specimens differs from A. caborojoensis by having a considerable distance between the second testis and the end of body, meanwhile in A. caborojoensis it is very close to the posterior end (Fischthal & Acholonu, 1976). Amphiorchis sp. possess the genital pore lateral to the ovary, and the caeca end in an asymmetrical position, in contrast in A. indicum the genital pore is posterior to the ovary and the caeca end symmetrically (Simha & Chattopadhyaya, 1978). Despite Amphiorchis sp. shares the same asymmetry in the length of the caeca than A. indicus, the former has less dense vitellaria and have not so voluminous posterior testis. The testes in Amphiorchis sp. are located in the posterior half of body, whereas in A. indicus the testes are located near to the caecal bifurcation and the anterior testis is clearly located in the anterior half of body (Mehrotra, 1973; Gupta & Mehrotra, 1981). Finally, Amphiorchis sp. differs from A. stacyi because the vitelline follicles begin at the level of the caecal bifurcation and they are smaller than those in A. stacyi. Also, in present specimens the caeca are asymmetric, whereas in A. stacyi they are symmetric (Werneck & Greiner, 2018).

### Discussion

Considering that the genus Amphiorchis had only been registered for sea turtles since its description by Price (1934) (see table 1), the finding of these specimens in a freshwater turtle is very striking. The Martin stream flows to the Rio de La Plata, which forms a large estuary (see Fig. 3) with mixtures of fresh and salt waters and flows into the sea at the north of Buenos Aires province, which is a path of constant exchange between the two environments (Guerrero, 1998). There are records of sea turtles in the rivers that flow into the Rio de la Plata (i.e. Dermochelys coriacea (Vandelli), and also there are records of *H. tectifera* specimens in estuarial environments with marine influence areas near Buenos Aires province coast (Bona et al., 2009; Carman et al., 2011). This point of contact could be one of the ways in which marine parasite species diverged in freshwater species, gradually adapting to the physical and chemical changes that occur in this transition, differentiating and conquering empty niches.

The presence of *Amphiorchis* sp. in *H. tectifera* represents the first record of the genus in a species of freshwater turtle and extends the geographic range since it was not registered in any marine species near the Argentine coasts.

The features of specimens here describe would indicate the presence of a new species of *Amphiorchis*. However, it is necessary to found more and well preserved mature specimens for could be able to corroborate this hypothesis. *Amphiorchis* sp. here found is smaller in size than other species in the genus. It could be explained by the size of the host, given that *H. tectifera* does not exceed 35 cm, whereas the sea turtles are bigger. It is known that there is a positive correlation between the body size of host and length of parasite (Poulin, 2007).

Although it is possible to hypothesize that the presence of *Amphiorchis* sp. in a freshwater turtle is accidental, the fact that the cercarie actively infects its definitive host and that, despite not having eggs, the specimens found were mature, it is feasible to propose that *H. tectifera* acts as definitive host of this *Amphiorchis* species. In *H. tectifera* there were reported four species of digeneans, *Cheloniodiplostomum testudinis* (Dubois, 1936) and *Cheloniodiplostomum argentinensis* Palumbo and Diaz, 2018 in Argentina, *Nematophila grandis* (Diesing, 1839) in Paraguay, and *Pseudotelorchis devincenzii* (Catto and Amato, 1993) and *Telorchis platensis* Mane-Garzon and Gil, 1961 in Uruguay (Fernandes & Kohn, 2014; Palumbo & Diaz, 2018). The presence of *Amphiorchis* sp. in *H. tectifera* represents the sixth digeneans species reported for this turtle species being the third in Argentina.

### **Ethical Approval**

All animals were cared in accordance with the Guidelines for use of live amphibians and reptiles in field and laboratory research (Am. Soc. Ichth. and Herpt., 1987).

# **Conflict of Interest**

Authors state no conflict of interest.

#### Acknowledgements

We would like to thank Leandro Alcalde (ILPLA) for providing the host. This research was partially funded by UNLP (N828 to JD).

# References

BONA, P., HEREDIA, S., DE LA FUENTE, M. (2009): Tortugas continentales (Pleurodira: Chelidae) en la formación Roca (Daniano), provincia de Rio Negro, Argentina [Continental turtles (Pleurodira: Chelidae) in the Roca (Daniano) formation, Rio Negro province, Argentina]. *Ameghiniana*, 46: 255 – 262

CARMAN, V.G., ÁLVAREZ, K.C., PROSDOCIMI, L., INCHAURRAGA, M.C., DELLACASA, R.F., FAIELLA, A., ECHENIQUE, C., GONZÁLEZ, R., ANDREJUK, J., MIANZAN, H.W., CAMPAGNA, C., ALBAREDA, D.A. (2011): Argentinian coastal waters: A temperate habitat for three species of threatened sea turtles. *Mar. Biol. Res.*, 7: 500 – 508. DOI:10.1080/17451000 .2010.528772

CRIBB, T.H., CRESPO-PICAZO, J.L., CUTMORE, S.C., STACY, B.A., CHAP-MAN, P.A., GARCIA-PARRAGA, D. (2017): Elucidation of the first definitively identified life cycle for a marine turtle blood fluke (Trematoda: Spirorchiidae) enables informed control. *Int. J. Parasitol.*, 47: 61

#### - 67. DOI: 10.1016/j.ijpara.2016.11.002

DUTRA, G.H.P., SILVA, A.N.E., NASCIMENTO, C.L., WERNECK, M.R. (2012): Lesões macroscópicas e histopatológicas da infecção por helmintos da Família Spirorchiidae em *Eretmochelys imbricata* Linnaeus 1758 (Testudines, Chelonidae): relato de um caso no litoral brasileiro [Macroscopic and histopathological lesions give infection by helminths of the Family Spirorchiidae in *Eretmochelys imbricata* Linnaeus 1758 (Testudines, Chelonidae): account of a non-coastal Brazilian case]. *Nat. Resour. Aquidabã*, 2: 83 – 89. DOI: 10.6008/ESS2237-9290.2012.001.0006

DYER, W.G., WILLIAMS, E.H., BUNKLEY-WILLIAMS, L., MOORE, D. (1995): Some digeneans (Trematoda) of the Atlantic hawksbill turtle *Eretmochelys imbricata imbricata* (Testudines: Cheloniidae) from Puerto Rico. *Proc. Helminthol. Soc. Wash.*, 62: 13 – 17

FERNANDES, B.M.M., KOHN, A. (2014): South American trematodes parasites of amphibians and reptiles. Oficina de livros, Rio de Janeiro, Brazil, 228pp.

FISCHTHAL, J.H., ACHOLONU, A.D. (1976): Some digenetic trematodes from the Atlantic hawksbill turtle, *Eretmochelys imbricate imbricata* (L) from Puerto Rico. *Proc. Helminthol. Soc. Wash.*, 43: 174 – 185 GUERRERO, R.A. (1998): Oceanografía física del estuario del Rio De La Plata y el sistema costero de El Rincón. *INIDEP informe técnico*, 21: 29 – 54

GUPTA, N.K., MEHROTRA, V. (1981): On two blood flukes (Trematoda) of the family Spirorchiidae Stunkard, 1921 from Indian marine turtles. *Acta Parasitol.*, 28: 11 – 20. DOI: 10.1590/S0102-09352008000300021

MEHROTRA, V. (1973): Digenea from some reptilian host in India. In: *Proceedings 60th Indian Science Congress*, part IV, Abstracts 46-47

Oguro, Y. (1938): A new blood fluke, *Amphiorchis lateralis* nov. sp. (Spirorchiidae) found in a marine turtle in Japan. *J.Sci. Hiroshima Univ.*, 6: 1 - 4

PALUMBO, E., DIAZ, J.I. (2018): New species and new record of the genus *Cheloniodiplostomum* (Trematoda, Proterodiplostomidae, Polycotylinae), parasites of freshwater turtles from Argentina. *Parasitol. Res.*, 117: 767 – 773. DOI: 10.1007/s00436-018-5750-9

PLATT, T.R. (2002): Family Spirorchiidae Stunkard. In: GIBSON, D.I., JONES, A., BRAY, R.A. (Eds) *Keys to the Trematoda, Vol. 1*. CABI Publishing, London, U.K., pp. 453 – 467. DOI: 10.1186/1756-3305-2-9 PRICE, E.W. (1934): New genera and species of blood flukes from a marine turtle, with a key to the genera of the family Spirorchidae. *J. Wash. Acad. Sci.*, 24: 132 – 141

SANTORO, M., GREINER, E.C., MORALES, J.A., RODRIGUES-ORTIZ, B. (2006): Digenetic trematode community in nesting green sea turtles (*Chelonia mydas*) from Tortuguero National Park, Costa Rica. *J. Parasitol.*, 92: 1202 – 1206. DOI: 10.1645/GE-866R.1

SANTORO, M., MORALES, J.A., RODRIGUEZ-ORTIZ, B. (2007): Spirorchiidiosis (Digenea: Spirorchiidae) and lesions associated with parasites in Caribbean green turtles (*Chelonia mydas*). *Vet. Rec.*, 161: 482 – 496. DOI: 10.1136/vr.161.14.482

SANTORO, M., DI NOCERA, F., IACCARINO, D., LAWTON, S.P., CERRONE,

A., DEGLI UBERTI, B., D'AMORE, M., AFFUSO, A., HOCHSCHEID, S., MAFFUCCI, F., GALIERO, G. (2017): Pathology and molecular analysis of *Hapalotrema mistroides* (Digenea: Spirorchiidae) infecting a Mediterranean loggerhead turtle *Caretta caretta*. *Dis*. *Aquat. Org.*, 124: 101 – 108. DOI: 10.3354/dao03117

SIMHA, S.S., CHATTOPADHYAYA, D.R. (1970): A new genus and species of a blood flukes, *Squaroacetabulum solus*, from the ventricle of the heart of a marine turtle, *Chelone mydas*. *Zool. Anz.*, 184: 290 – 294

SIMHA, S.S., CHATTOPADHYAYA, D.R. (1978): Studies on the trematode parasite of reptiles found in India contribution to the knowledge of blood flukes from the marine turtles, from the Gulf of Manar, south India. *J. Zool. Soc. India*, 30: 69 – 78

WERNECK, M.R., GALLO, B.G., SILVA, R.J. (2008): Spirorchiids (Digenea: Spirorchiidae) infecting a Hawksbill sea turtle *Eretmochelys imbricata* (Linnaeus 1758) from Brazil. *Arq. Bras. Med. Vet. Zootec.*, 60: 663 – 666. DOI: 10.1590/S0102-09352008000300021

TURNER, H.M., CORKUM, K.C. (1977): New snail host for *Spirorchis scripta* Stunkard, 1923 (Digenea - Spirorchiidae) with a note on seasonal incidence. *Proc. Helminthol. Soc. Wash.*, 44: 225 – 226. WERNECK, M.R., GREINER, E. (2018): *Amphiorchis stacyi* n. sp. (Digenea: Spirorchiidae) in the heart of a green turtle from Florida, USA and the literature review of *Amphiorchis* (Price, 1934). *Parasitol.* 

Res., 117: 1709 - 716. DOI: 10.1007/s00436-018-5846-2

WERNECK, M.R., LIMA, E.H.S.M., GALLO, B.M., SILVA, R.J. (2011): Occurrence of *Amphiorchis solus* (Simha and Chattopadhyaya, 1970) (Digenea, Spirorchiidae) infecting the Green turtle *Chelonia mydas* Linnaeus, 1758 (Testudines, Cheloniidae) in Brazil. *Comp. Parasitol.*, 78: 200 – 203. DOI: 10.1654/4435.1

WERNECK, M.R., LIMA, E.H.S.M., PIRES, T., SILVA, R.J. (2015): Helminth parasites of the juvenile hawksbill turtle *Eretmochelys imbricata* (Testudines: Cheloniidae) in Brazil. *J. Parasitol.*, 101: 500 – 503. DOI: 10.1645/13-479.1

WERNECK, M.R., MEDEIROS, L.S. (2016): Report of the fourth specimen of *Amphiorchis solus* (Simha and Chattopadhyaya, 1970) Platt, 2002 46 years after the original description. *Helminthologia*, 53: 391 – 395. DOI: 10.1515/helmin-2016-0020

WERNECK, M.R., SILVA, R.J. (2013): Occurrence of *Amphiorchis indicus* Mehrotra, 1973 (Digenea, Spirorchiidae) infecting Green Turtle *Chelonia mydas* Linnaeus, 1758 (Testudines, Cheloniidae) in Brazil. *Braz. J. Biol.*, 73: 225 – 227. DOI: 10.1590/S1519-69842013000100026

WERNECK, M.R., SILVA, R.J. (2015): Helminth parasites of juvenile green turtle *Chelonia mydas* (Testudines: Cheloniidae) in Brazil. *J. Parasitol.*, 101: 713 – 716. DOI: 10.1645/15-780